93° Congresso Nazionale S.O.I.

Corso Istituzionale SOI di  
Aggiornamento Permanente

**Retina**



93°

Società Oftalmologica Italiana

**CONGRESSO NAZIONALE**

Roma, 29 novembre - 2 dicembre 2013

Centro Congressi Rome Cavalieri

*...dove si incontrano i protagonisti dell'oftalmologia*





Dott.  
Fabrizio Camesasca  
Espazio Camesasca  
Specialista Oculista

# Proprio quando tutto sembrava perduto...

## Dott. Fabrizio Camesasca

Aiuto

U.O. di Oculistica

Istituto Clinico Humanitas

Rozzano - Milano



93°

Società Oftalmologica Italiana  
**CONGRESSO NAZIONALE**

Roma, 29 novembre - 2 dicembre 2013

Centro Congressi Rome Cavalieri

*...dove si incontrano i protagonisti dell'oftalmologia*

*Non ho interessi  
commerciali con  
l'argomento della  
presentazione*

# Cataratta

- **12.04.2011** Intervento per entropion OD
- **03.06.2011.** Intervento per cataratta OD
- Rottura capsulare
- Vitrectomia anteriore
- Impianto IOL pieghevole nel solco
- **04.06.2011** edema corneale, pieghe della descemet, camera formata, IOL in sede

# Rottura Capsulare



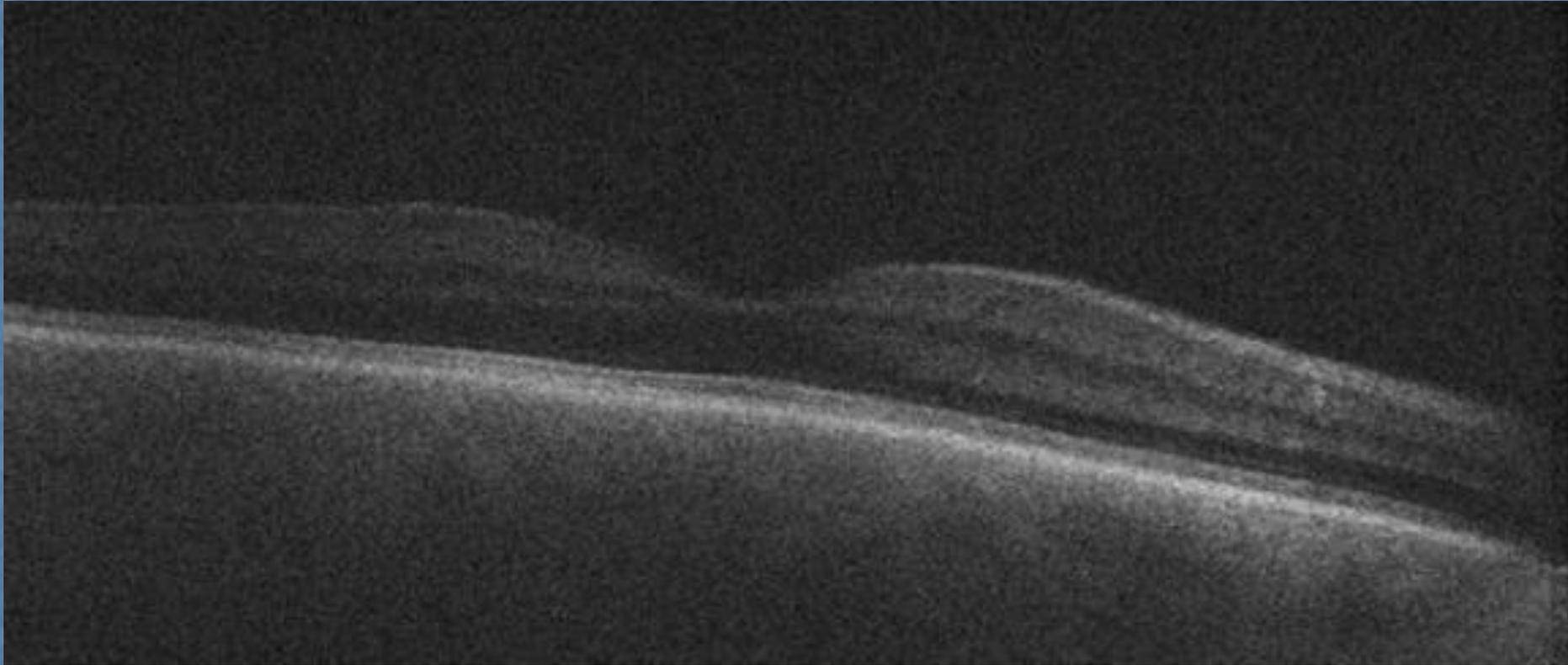

08.06.11

# Postoperatorio

*2-4 settimane*

- **15.06.2011** VOD 0.5 +2.00 -3.75 (115)
- Congiuntivite
- Piccolo frammento di corticale in camera vitrea a h 6
- Terapia con diversi antibiotici, steroidi
- **28.06.11** Chemosi palpebrale
- Tyndall 0.5+ in camera anteriore
- Tampone congiuntivale

# Postoperatorio

*6 settimane*

- 14.07.11. Reazione allergica a collirio
- Infiammazione da sutura di pregressa chirurgia palpebrale (ectropion)
- Gonfiore zigomo dx
- VOD 0.2 lnm
- Iniziale CME

10.07.11



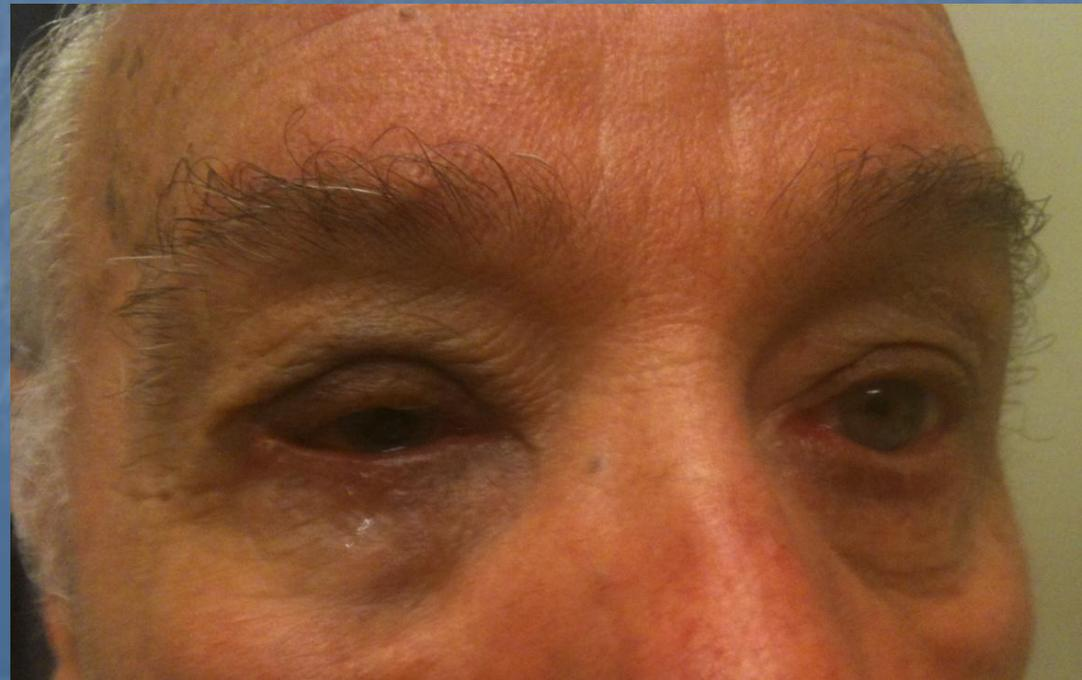

# CME



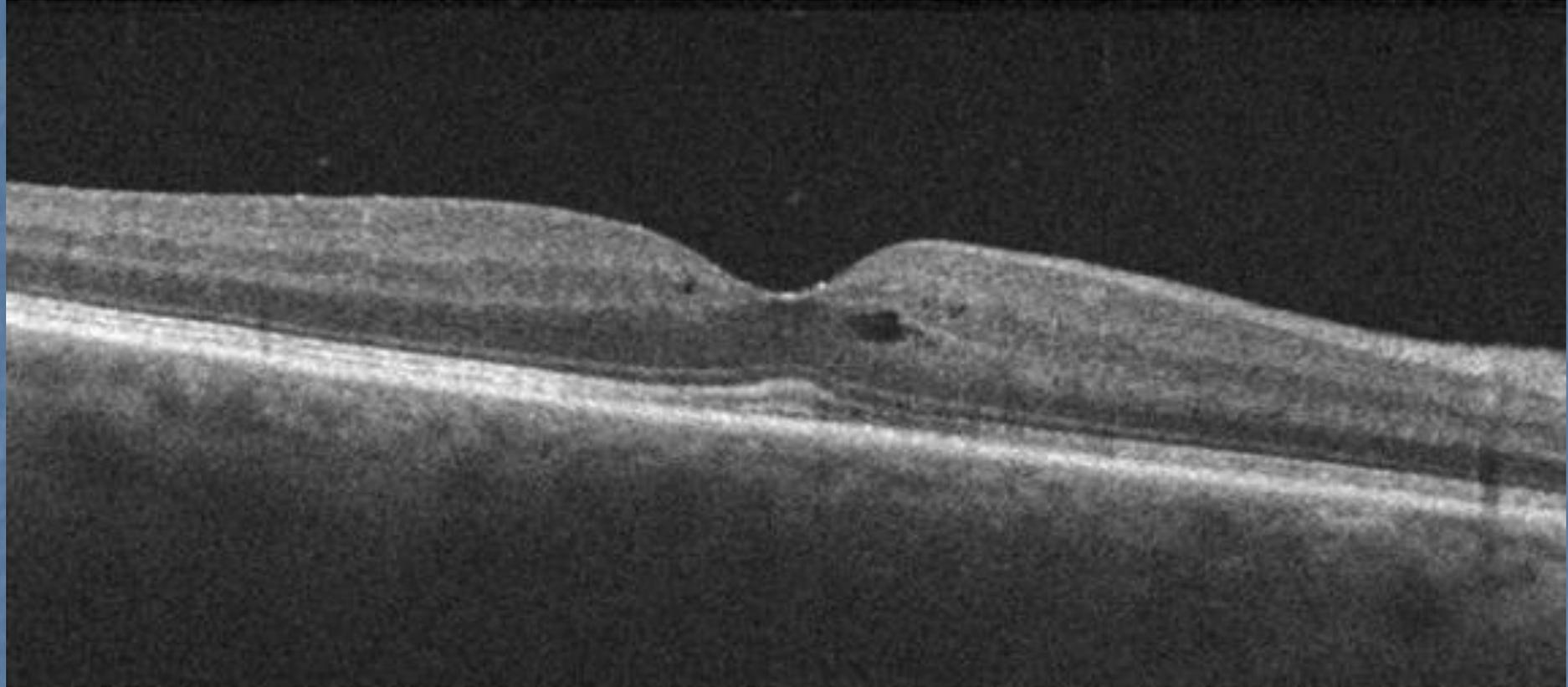

05.07.11

# Postoperatorio

*10 settimane*

- 10.08.13 Peggioramento quadro clinico
- Aumento chemosi ed edema palpebrale
- Terapia steroide sistemica

18.08.11



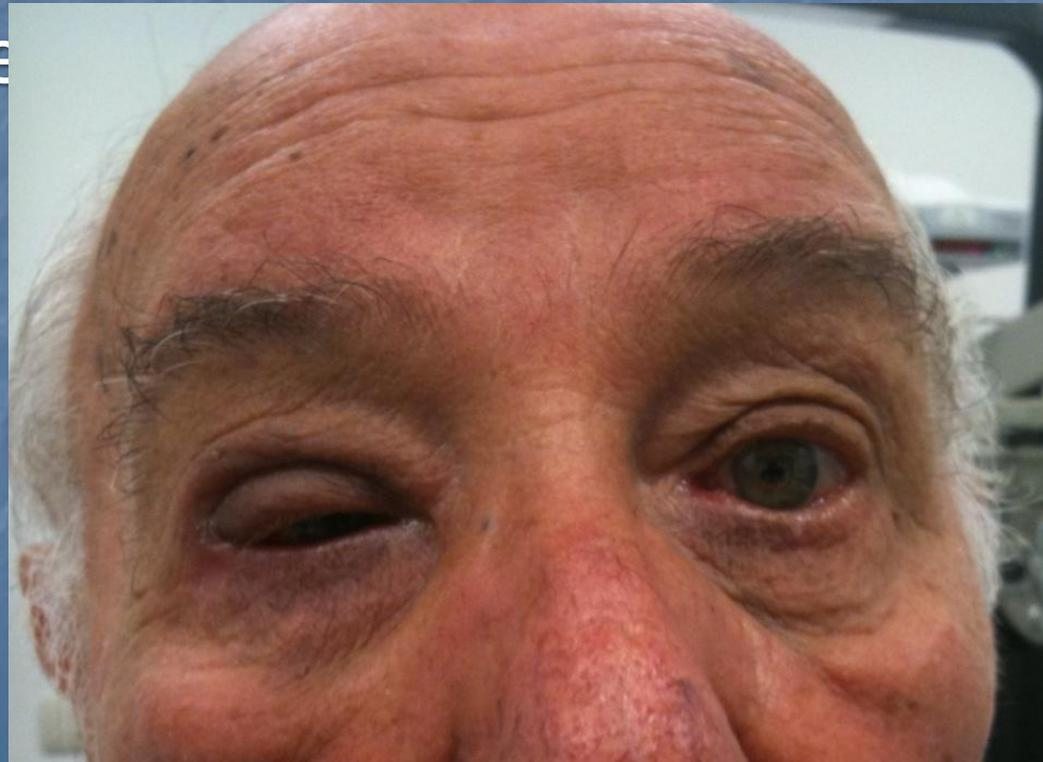

# 3 mesi postop - CME franco



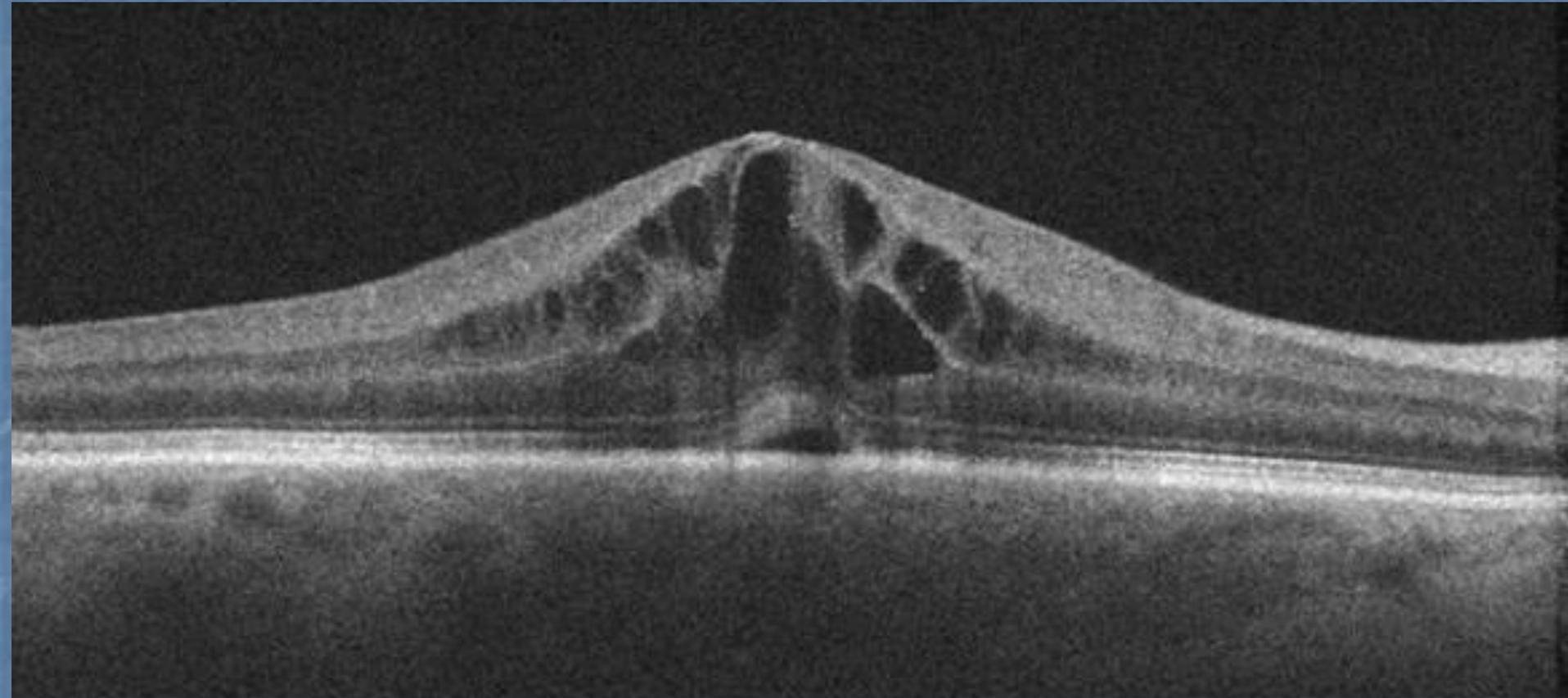

10.09.11

# CME

- 17.09.11 Incisione di raccolta purulenta canto esterno OD
- Importante edema palpebrale (estrusione sutura)
- Tyndall cellulare 1+, lievi depositi endoteliali, opacità capsulare
- Persistenza ipovisus
- Resistente a due cicli di steroidi sistemici
- 29.09.11 YAG laser OD



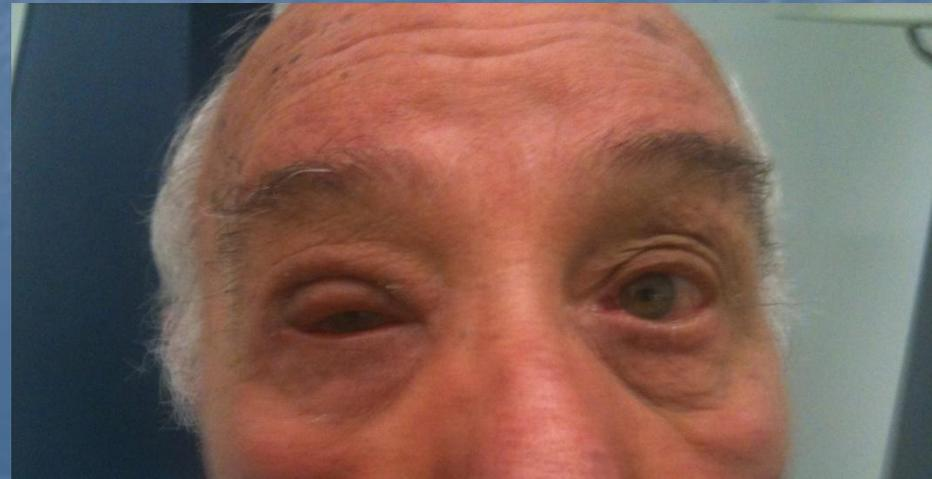

# CME



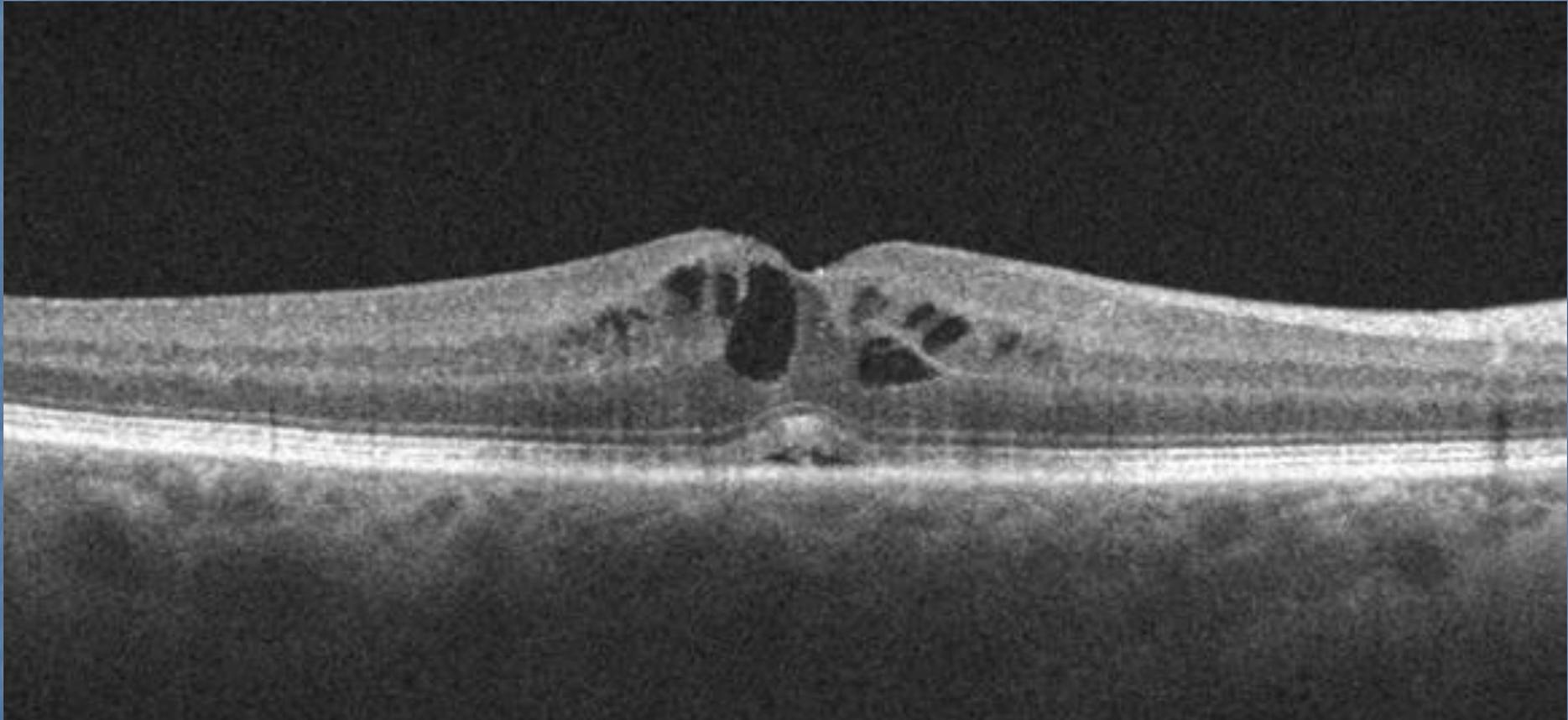

18.10.11

# CME

- 09.11.11 Risoluzione chemosi e congiuntivite
- Permane ipovisus: VOD 0.12 -0.125 -0.75 (40)
- Pianificata **vitrectomia** e peeling ILM ...
- 15.11.11 Persistente epifora
- Effettua TAC massiccio faciale in 3 D.
- Stabilità edema maculare

# Postoperatorio

*9 mesi*

- Controllo il giorno prima della vitrectomia
- VOD 1.0 naturali....



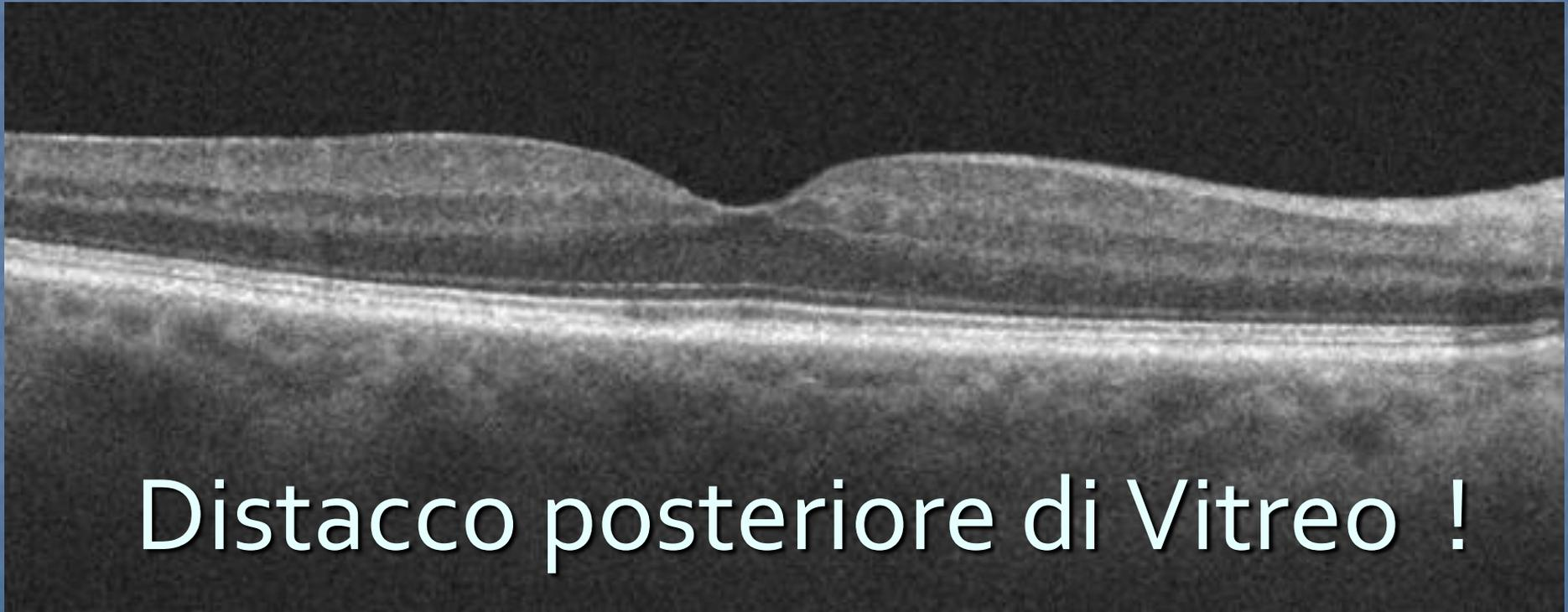

06.03.12

# Rottura Capsulare

Name: **Alicino, Giuseppe**      **Previous**      **Current**      

ID: CZM54218061      Exam Date: 7/5/2011      9/10/2011      Studio Dott. F. Camesasca

DOB: 1/26/1937      Exam Time: 4:49 PM      10:54 AM

Gender: Male      Serial Number: 4000-7180      4000-7180

Doctor:      Signal Strength: 9/10      6/10

**Macular Change:Macular Cube 512x128**      **OD**   **OS**

Registration: **Automatic**

Registration succeeded

Exam from 7/5/2011 4:49 PM

Exam from 9/10/2011 10:54 AM

Fovea: 244, 64

Fovea: 244, 64



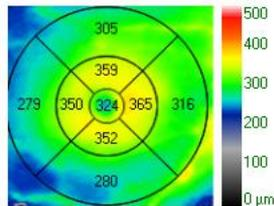

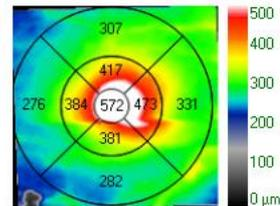

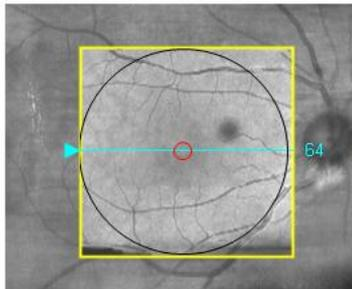

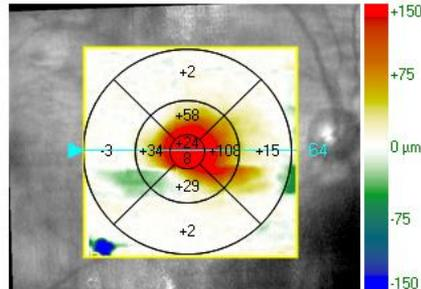

Overlay: OCT Fundus      Transparency: 0 %

Overlay: ILM-RPE Difference      Transparency: 0 %

Extracted B-Scan



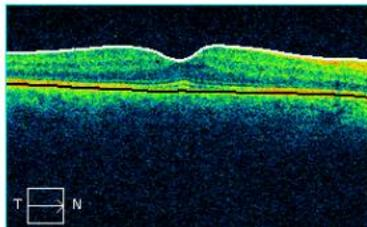

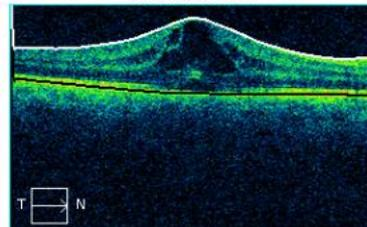

Name: **Alicino, Giuseppe**      **Previous**      **Current**      

ID: CZM54218061      Exam Date: 11/9/2011      3/6/2012      Studio Dott. F. Camesasca

DOB: 1/26/1937      Exam Time: 6:22 PM      8:12 PM

Gender: Male      Serial Number: 4000-7180      4000-7180

Doctor:      Signal Strength: 9/10      10/10

**Macular Change:Macular Cube 512x128**      **OD**   **OS**

Registration: **Automatic**

Registration succeeded

Exam from 11/9/2011 6:22 PM

Exam from 3/6/2012 8:12 PM

Fovea: 231, 66

Fovea: 231, 66



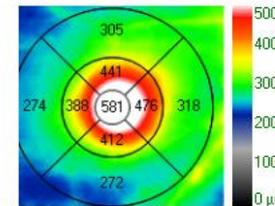

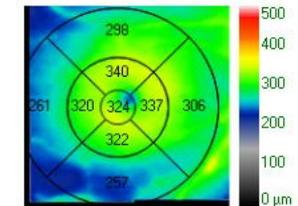

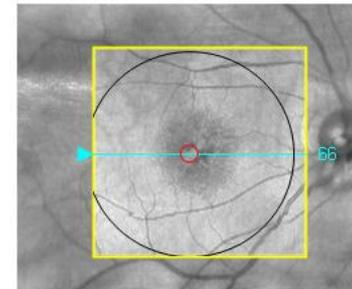

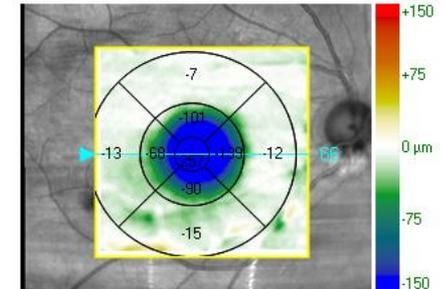

Overlay: OCT Fundus      Transparency: 0 %

Overlay: ILM-RPE Difference      Transparency: 0 %

Extracted B-Scan

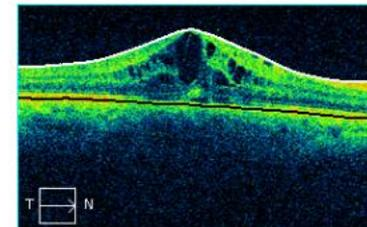

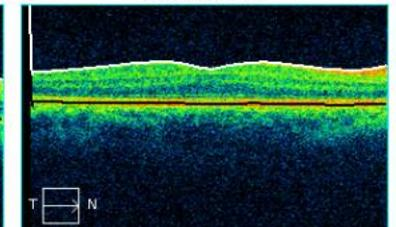

# Risoluzione Spontanea...

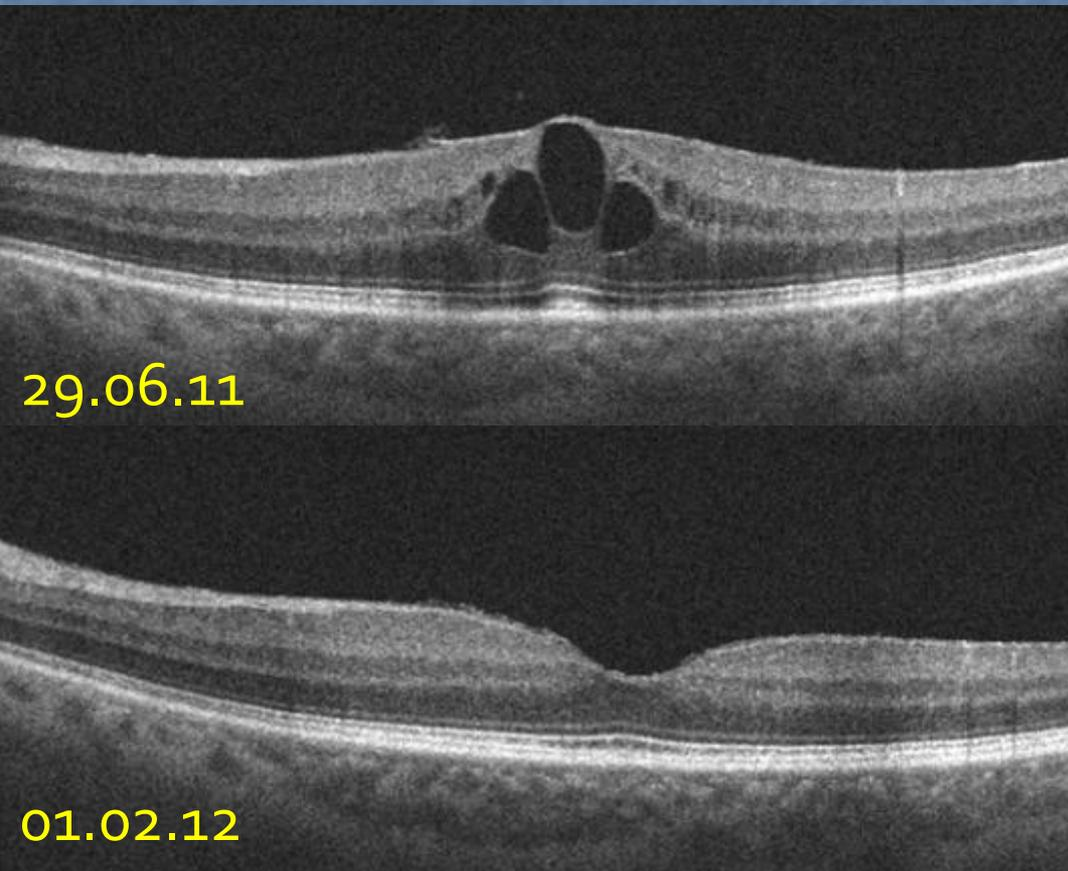

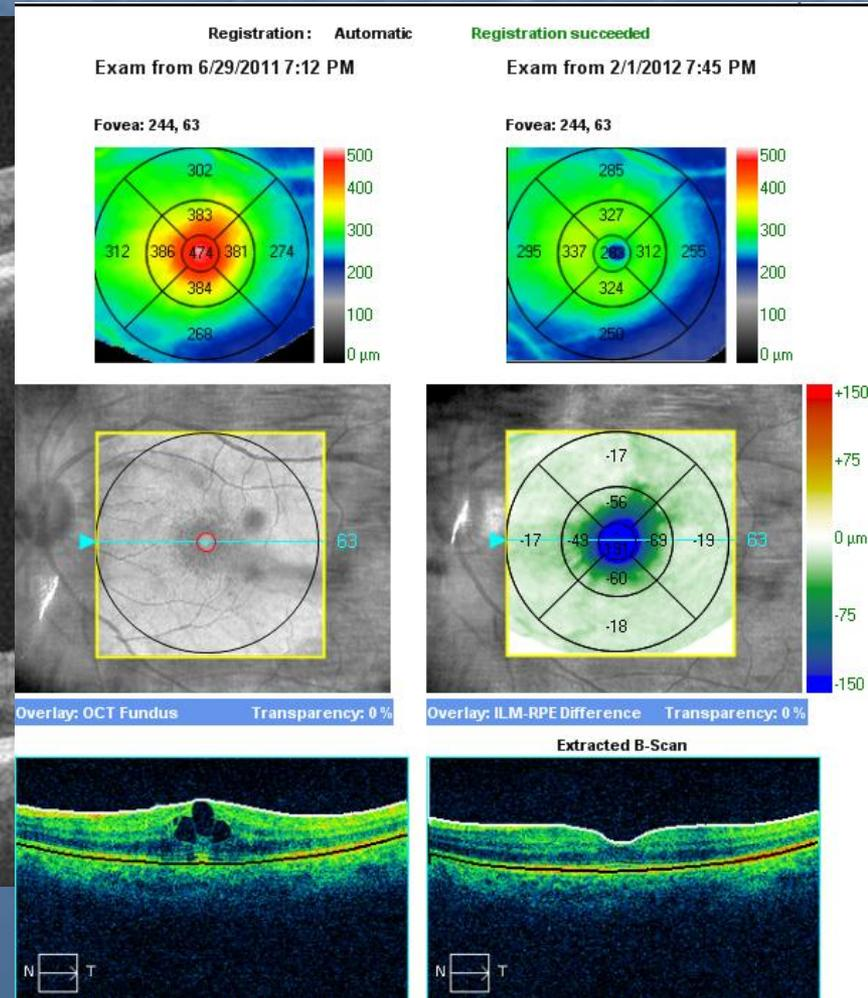

# Risoluzione Spontanea...

26.07.11



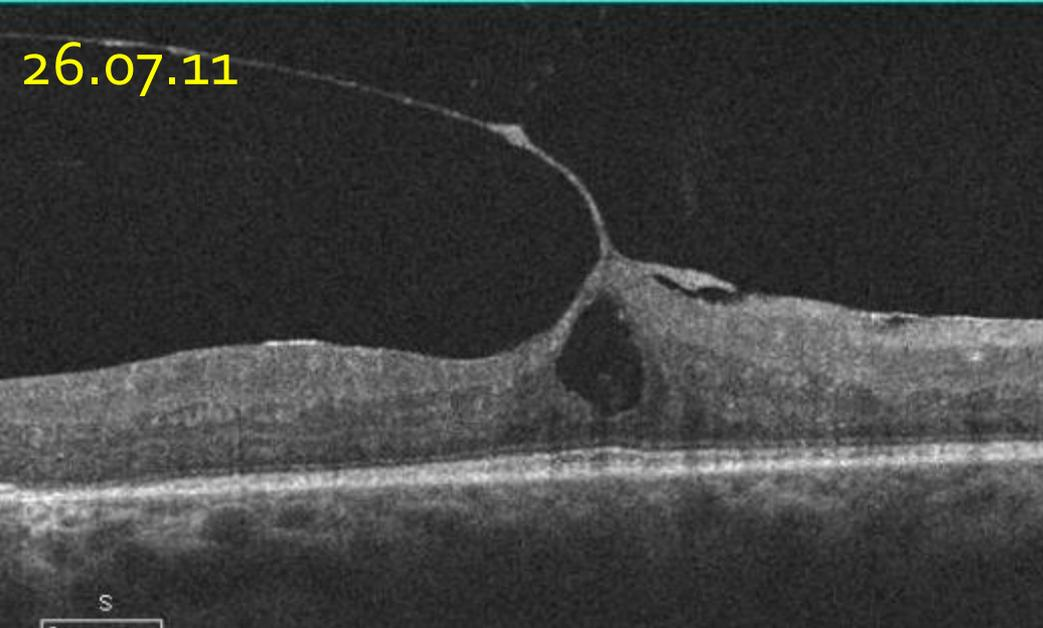

29.08.11





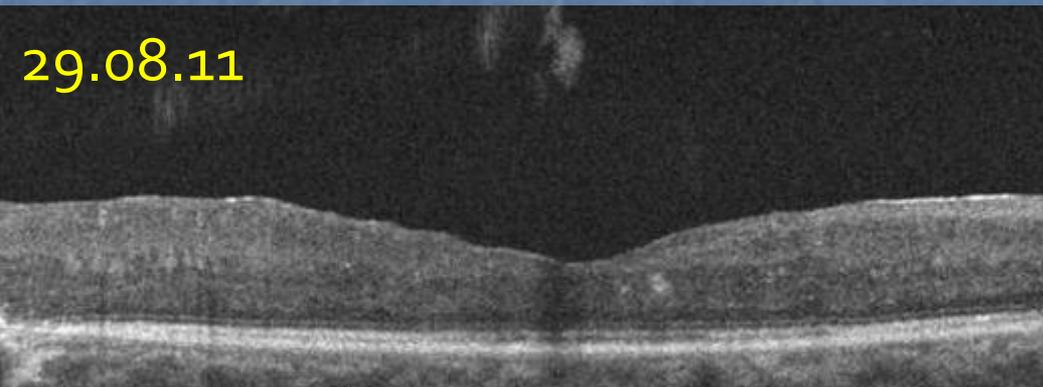

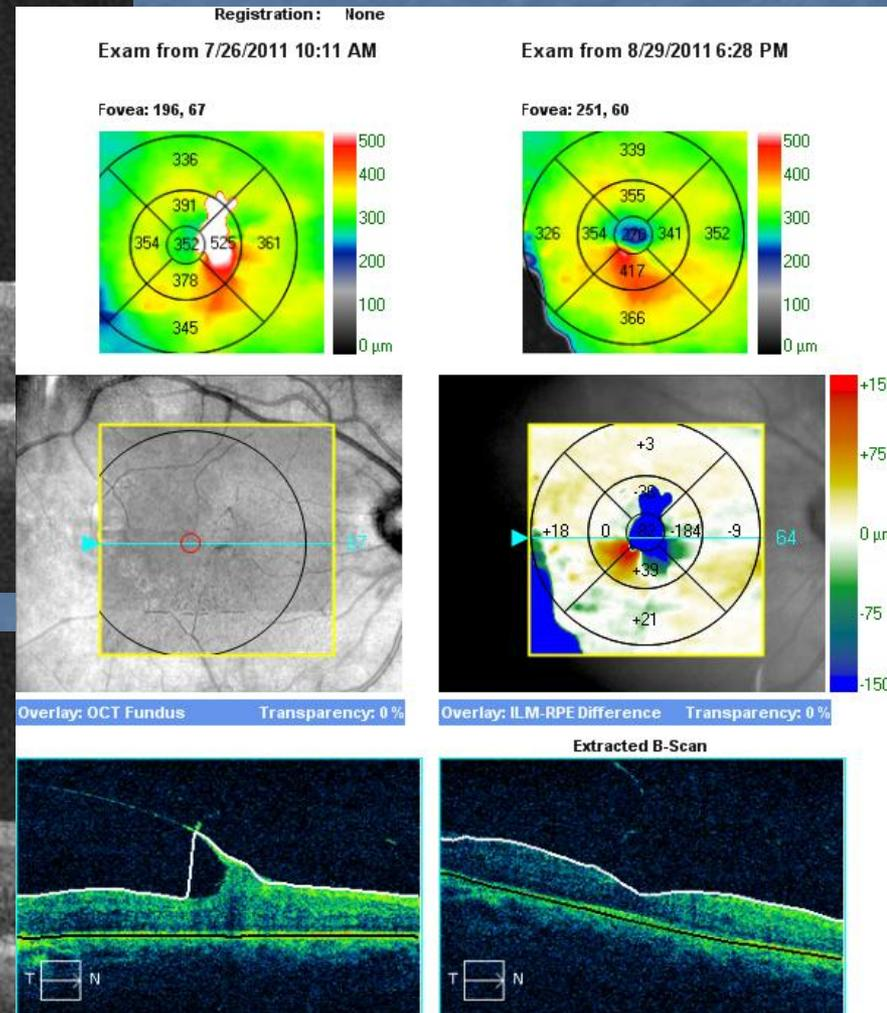

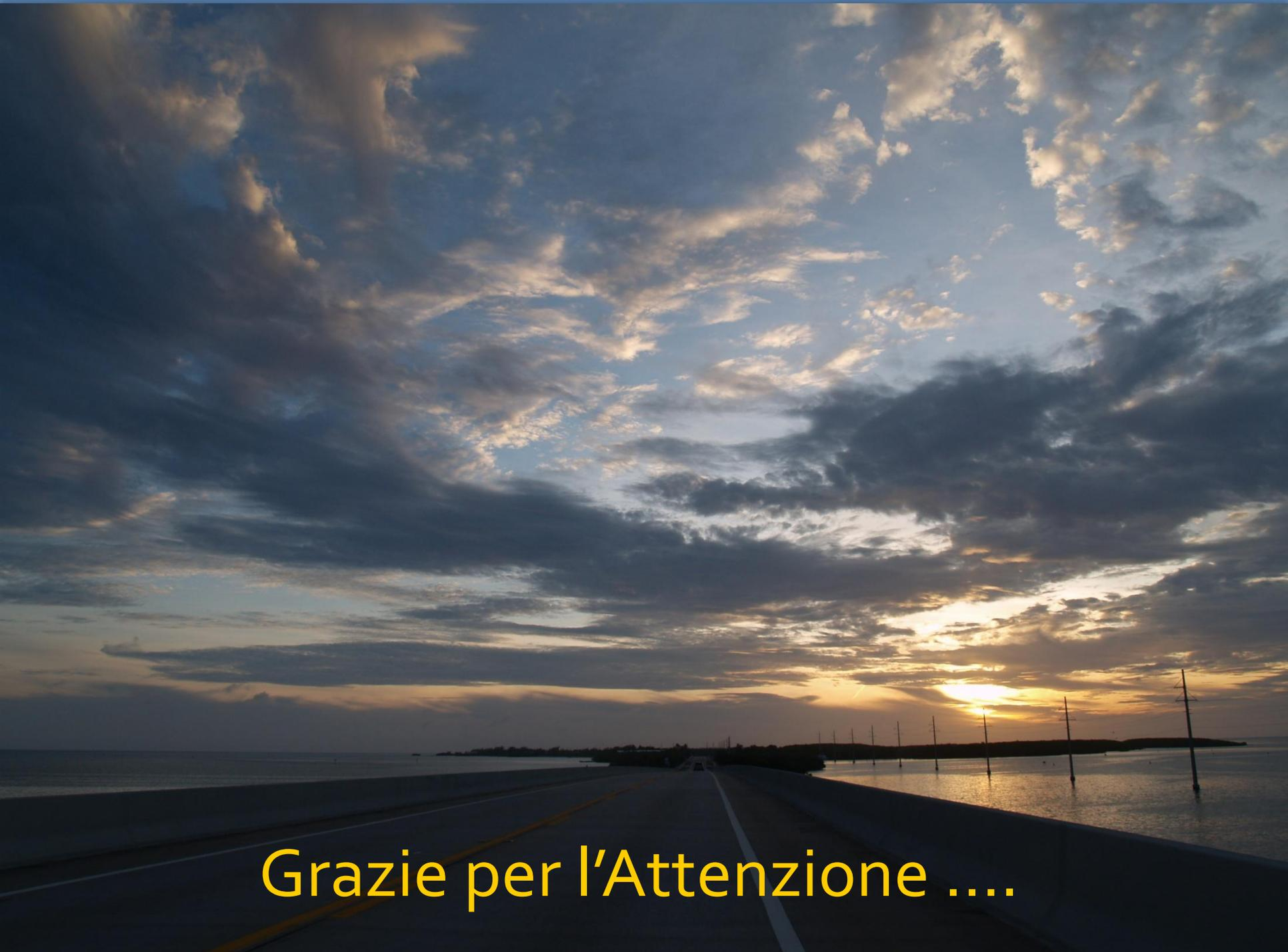

Grazie per l'Attenzione ....